



Date : 02-04-2025

MEDICAL REPORT

Our patient BHUVANA SATHISH KUMAR KRISHNARAJ REDDY(46320), reviewed our clinic for assessment of

PC : COUGH WHICH IS DRY SOMETIMES THICK MUCOUS , EAR PAIN , AND SECRETIONS COMING OUT OF EAR

FAMILY HX OF DIABETESE

O/E : LOOK LETHARGIC

AR CANAL IS FULL OF SECRETIONS

.

HPI : PC : COUGH WHICH IS DRY SOMETIMES THICK MUCOUS YELLOW IN COLOUR, EAR PAIN , AND FEELS EAR BLOCK ON RT SIDE AND SECRETIONS COMING OUT OF EAR (RIGHT) ASSOCIATED WITH LOW GRADE FEVER AND MALAISE

POLY URIA , POLYDYSPIA

FAMILY HX OF DIABETSE TYPE 2

Examination : LOOK PALE , IRRITABLE ,
SLIGHT HYPEREMIA OF PHARYNX
RIGHT EAR CANAL SEROUS SECRETIONS AND WHITISH PATCH IN EXT AUDITORY CNAL AND FEW HYPERMEIC PATCHES

ACUTE OTTITIS MEDIA

Impression : ACUTE PHARYNGITIS

DIABETESE SCREENING

CBC, CRP

Recommendation : TAB CUAM 625 TWICE DAILY
TAB GUPISONE 5 MG ONCE DAILY
TAB ARTIZ 10 MG EVENING

This report has been dictated at the request of the patient. I hope that it satisfied your records. Please do not hesitate to contact us if we can be of any further assistance in any particular way.

DR Amaizah - General - DHA-P-98486553

Doctor Sign/Stamp:



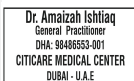

E Mail: pmcarjan@irhamhealth.com | Tel: 04 770 0948 | Fax: 04 297 4343 | P.O Box : 80418
Al salam Building, Al Barsha South, Arjan Near Miracle Graden, Dubai, United Arab Emirates.