



Date : 22-04-2025

MEDICAL REPORT

Our patient MOHAMED TAREK MOUSSA NASSAR MOUSSA(46490), **reviewed our clinic for assessment of**

PAIN , BLEEDING AFTER INJURY WITH GLASS ON LRFT HAND IN HOME WHILE HANDLING BROKEN GLASS PIECES 14L04L25

LACERATION ON INTERDIGIT WEB CAUSED BY BROKEN GLASS

HE WORKS AS ENGINEER

O/E : 2*2 CM LACERTION WHICH IS DEEP INVOLVING MUSCLE WITHOUT FOREIGN BODY

HPI : pain and ,bleeding cuased by injury to left hand (2nd interdigital space) with piece of glass while handling broken glass at home on 14/04/25
he is engineer by profession

Examination : **2*2 CM LACERTION on 2nd intergitital space of left hand WHICH IS DEEP INVOLVING MUSCLE WITHOUT FOREIGN BODY**
which is bleeding perfusly
edges of laceration are regular

Impression : laceration without foreign sharp object (broken glass piece)
pain

laceration needs to be repaired under local anesthesia with suture to stop bleeding and for wound healing folowed by dressing of wound

Recommendation : tab voltaren
fusibact cream

This report has been dictated at the request of the patient. I hope that it satisfied your records. Please do not hesitate to contact us if we can be of any further assistance in any particular way.

DR Amaizah - General - DHA-P-98486553

Doctor Sign/Stamp:



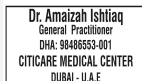

Dr. Amaizah Ishtiaq
General Practitioner
DHA: 98486553-001
CITICARE MEDICAL CENTER
DUBAI - U.A.E

E Mail: pmcarjan@irhamhealth.com | Tel: 04 770 0948 | Fax: 04 297 4343 | P.O Box : 80418
Al salam Building, Al Barsha South, Arjan Near Miracle Graden, Dubai, United Arab Emirates.